

1st PATIENT – Prof. V. MATEI

Age: 68 years old

Free medical history

PSA: 5,91 ng/ml

Biopsy (16/03/2015): Gleason score 6 (3+3)

R: 1/6 at 50% of this core

L: 3/6 micro foci <1%

MRI multiparametric: left large suspicious lesion
with hemorrhagic artifacts, small lesion with
no evidence of extra-capsular invasion

DRE: negative

1. 2. 3. 4. 5.

1. 2. 3. 4. 5.

1. 2. 3. 4. 5.

re: i	1	2	3	4	5
1	1	2	3	4	5
2	1	2	3	4	5
3	1	2	3	4	5
4	1	2	3	4	5
5	1	2	3	4	5

1 - 100% by g
 3 - intermediate; 4 - p a yr
 5 - highly suspicious of mal cy

SV



b



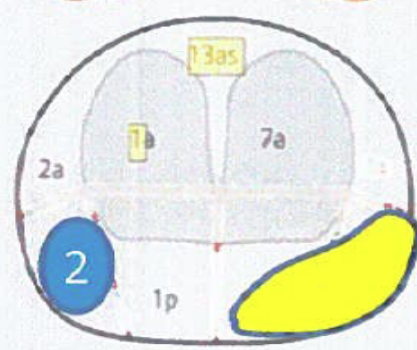

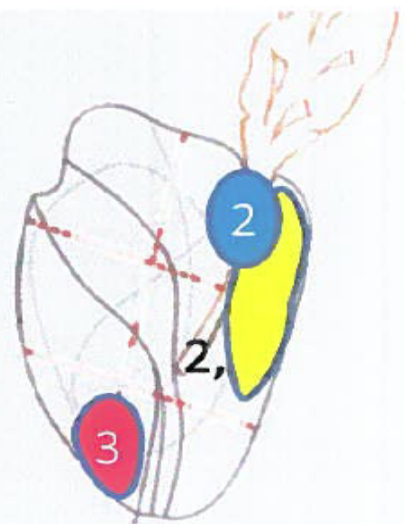

1



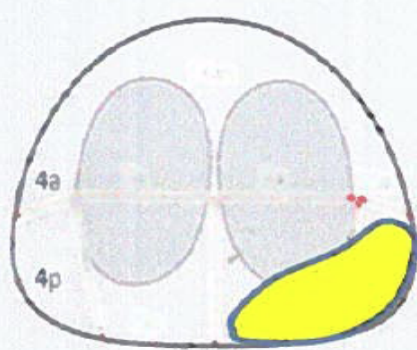

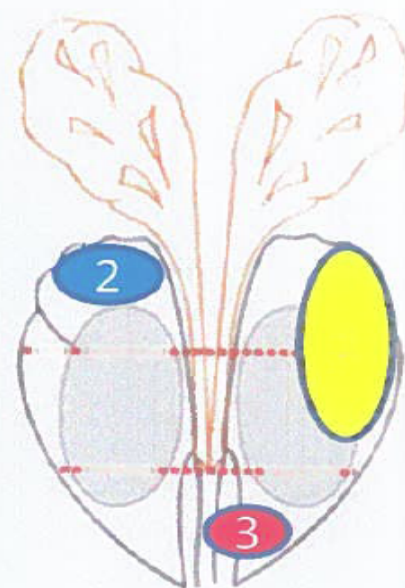

1



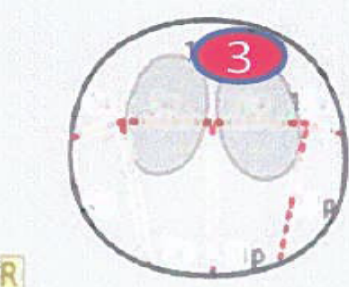

R

L