

2ND PATIENT - Prof. O. de COBELLI

Age: 57 years old

Previous operation: appendectomy

PSA: 4,61 ng/ml

Biopsy (26/03/2015): Gleason score 6 (3+3)

R: negative

L: (1/12) (3% of that core)

MRI multiparametric: left suspicious lesion
& smaller lesion

no evidence of extra-capsular invasion

DRE: negative

N

aproximadamente
ngl

Individual

Region	T2	LWI	OCE	MRT	Sum	PI-RADS
			4			

T I

:

:

:

:

:

:

:

:

:

n



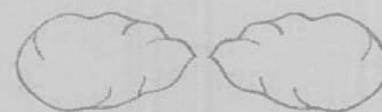

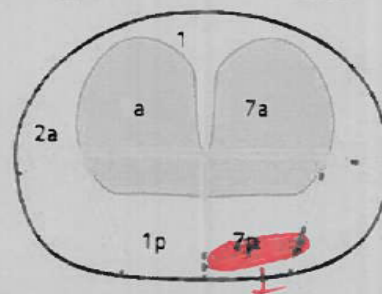

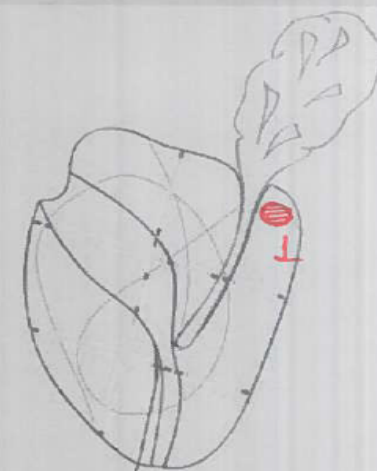

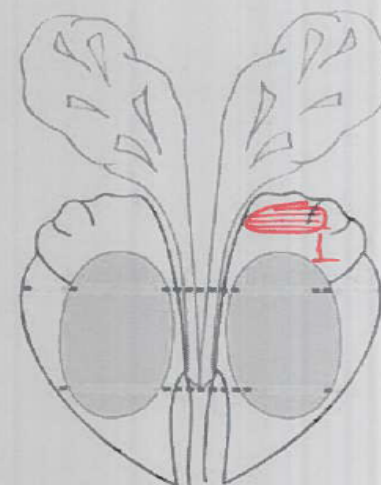

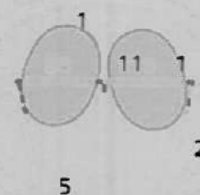

x